

Safe Removal of a Tightly Impacted Metal Vessel from the Face and Head of a Toddler using a Handheld Metal Cutter in the Emergency Department - A Case Report

Khatri LK¹, Govani DR², Swamy KB³, Mehta AR⁴, Midha PK⁵, Govani ND², Patel RR² and Patel RV^{2*}

¹Department of Pediatrics Emergency, Shree Swaminarayan Vishwamangal Gurukul PSM Hospital, Ahmedabad, India

²Department of Pediatrics and Pediatric Surgery, Postgraduate Institute of Child Health & Research and KT Children Govt University Teaching Hospital, Rajkot 360001, Gujarat, India

³Lincoln University College, 2, Jalan Stadium, SS7/15 SS7. 47301 Petaling Jaya, Selangor, Malaysia

⁴Department of Surgery at Tata Memorial Hospital, Mumbai, India

⁵J. Watumull Global Hospital & Research Centre, Medical Faculty of God Fatherly Spiritual University, Mount Abu, Rajasthan, India

Received Date : Mar 01, 2026

Accepted Date : Apr 09, 2026

Published Date : Apr 24, 2026

***Corresponding author:** Ramnik Patel, Department of Pediatric Surgery, Postgraduate Institute of Child Health and Research and K T Children Government University Teaching Hospital, Rajkot 360005, Gujarat, India, Tel: +447956896641; Fax: +441162893395; E-mail: ramnik@doctors.org.uk; ORCID: <http://orcid.org/0000-0003-1874-1715>

Citation: Khatri LK, Govani DR, Swamy KB, Mehta AR, Midha PK, Govani ND, et al. Safe Removal of a Tightly Impacted Metal Vessel from the Face and Head of a Toddler using a Handheld Metal Cutter in the Emergency Department - A Case Report. *Front Pediatr Child Health*. 2026;1(1):01-04.

Copyright: © 2026 Khatri LK. This is an open-access article distributed under the terms of the Creative Commons Attribution License, which permits unrestricted use, distribution, and reproduction in any medium, provided the original author and source are credited.

Abstract

Background: Facial entrapment in rigid metallic objects is rare in toddlers and may pose risks including airway compromise, soft-tissue injury, and psychological distress. Removal becomes challenging when non-invasive methods fail and specialized tools are unavailable.

Case Report: A 3-year-old boy presented with a tightly impacted aluminum alloy vessel over the perioral region. Manual traction and lubrication were unsuccessful. A controlled bedside procedure using a handheld 6-inch mini-bolt cutter, combined with soft-tissue protection and light procedural analgesia, enabled safe removal without injury. Bilateral otoscopic examination showed no hemotympanum. Non-accidental injury was considered and excluded based on consistent history, absence of suspicious injuries, and normal examination.

Conclusion: This case demonstrates a safe, reproducible, low-resource technique for managing unusual pediatric facial entrapments when specialized equipment is unavailable. Continuous monitoring, airway vigilance, and soft-tissue protection are essential for safe execution.

Keywords: Pediatric foreign body entrapment; Facial entrapment; Metal vessel injury; Soft-tissue protection; Improvised extraction technique; Handheld metal cutter; Airway safety; Low-resource clinical innovation

Introduction

Entrapment of the head or face in rigid metallic household objects is rare in toddlers but can pose risks including airway compromise, soft tissue injury, and psychological distress. Removal can be challenging when the object cannot be manually expanded or lubricated free. Emergency departments may not have specialized ring cutting or orthopedic tools suitable for facial entrapments. Previous reports highlight the importance of structured approaches to pediatric foreign body entrapment and

the need for adaptable techniques in emergency settings [1-4]. Techniques for managing rigid metallic entrapments in children have been described, emphasizing careful soft-tissue protection and controlled cutting methods [2]. Procedural sedation guidelines further support the safe conduct of such interventions in pediatric patients [3]. Additional case literature underscores the importance of shielding tissues during metal-cutting procedures to prevent thermal or mechanical injury [4].

This is a clinically meaningful case. Pediatric facial entrapment

in a rigid metallic object is encountered rarely in practice and is even more rarely documented with the level of procedural detail we have provided with the well-structured manuscript and the audiovisual material in particular - the photographs and video offer a clarity that text alone cannot achieve. The management approach described is practical and reproducible in low-resource emergency settings, and the topic is relevant and fills a genuine gap in the published literature.

Case Presentation

A previously well toddler 3 years old boy was brought to the emergency department after placing a small aluminum alloy vessel over the mouth and nose region during play. The vessel became tightly wedged, and caregivers were unable to remove it at home.

The child was alert, crying, and maintaining airway patency. There was mild erythema of the perioral skin but no bleeding or respiratory distress. Vital signs were stable. Manual traction and lubrication with liquid paraffin were attempted but unsuccessful due to the rigidity and tight seal of the vessel (Figures 1, 2 & Video).

Investigations

No imaging was required because the object was externally visible, non-sharp, and there were no signs of deeper injury. Continuous pulse oximetry and cardiorespiratory monitoring were used during the procedure. Bilateral otoscopic examination revealed no hemotympanum, no canal trauma, and normal tympanic membranes.

Differential diagnosis

Entrapment of head or face in rigid metallic or plastic objects, entrapment of limb or digit in metallic objects, airway obstruction (clinically excluded) and soft-tissue swelling causing secondary entrapment. Non-Accidental Injury (NAI) was considered with detailed history exploring family dynamics, general practitioner records, community nursing records and social service history and excluded based on consistent history, absence of bruising or suspicious injuries, and normal examination.

Treatment

A multidisciplinary team (pediatrics, emergency medicine, nursing) prepared for controlled removal. A written informed consent from the child's parents who were the legal guardians.

Key procedural steps included:

- Light procedural analgesia (non-sedative) rectal paracetamol and diclofenac suppositories for comfort and to minimize sudden movement.
- Wrapping the child securely to stabilize the torso and limbs.
- Inserting a protective barrier (gauze, tongue depressors, or thin plastic sheet) between the metal and the skin to prevent laceration or heat transfer.
- Use of a handheld 6-inch mini-bolt cutter (chrome-vanadium steel) to create two opposing cuts.
- Gently prying the metal apart and removing the vessel

without causing soft-tissue injury.

The procedure was completed without burns, lacerations, or airway compromise.

Outcome and follow-up

The child was observed for several hours. Facial erythema resolved spontaneously. There was no delayed swelling, bruising, or soft-tissue injury. Caregivers were counselled on home safety and supervision. No further follow-up was required.

Discussion

This report describes an unusual and challenging case of pediatric facial entrapment involving a rigid metal vessel that could not be removed using standard non-invasive techniques. The case demonstrates a safe, controlled, low-resource method using a handheld metal cutter with appropriate soft-tissue protection and procedural sedation. To our knowledge, published literature describing facial entrapment of this nature and its management in emergency settings is extremely limited. This case therefore adds practical, clinically relevant insights for emergency physicians, pediatricians, and clinicians working in resource-constrained environments.

Pediatric entrapment of metallic objects around the face is uncommon but potentially hazardous. Removal requires balancing urgency with safety, especially when tools that generate heat or mechanical force are used. Prior work on pediatric foreign-body entrapment management stresses the need for multidisciplinary planning and improvisation when standard equipment is unavailable [1].

Reports of rigid metallic entrapments in children describe similar challenges and highlight the value of simple, readily available tools when used with appropriate precautions [2]. Sedation guidelines support the use of light procedural sedation to minimize movement and maintain safety during interventions of this nature [3].

Literature on metal-cutting procedures in pediatric emergencies emphasizes the importance of soft-tissue shielding to prevent burns or lacerations, a principle directly applied in this case [4].

This case contributes to the limited evidence base by demonstrating that a handheld metal cutter-combined with protective barriers, continuous monitoring, and team coordination can be a safe and effective option for facial entrapments in low-resource settings.

We believe this case will be of interest to your readership because it highlights a safe, reproducible approach to an uncommon but potentially high-risk pediatric emergency scenario, emphasizing airway safety, multidisciplinary teamwork, and soft-tissue protection.

Learning points

- Unusual pediatric entrapments require creativity, planning, and multidisciplinary teamwork.
- Handheld metal cutters can be used safely in children when soft-tissue protection and analgesia are ensured.
- Airway safety and prevention of thermal injury are the

primary priorities.

- Low-resource solutions can be effective when standard methods fail.

Conclusion

This case demonstrates that even unusual pediatric facial entrapments can be managed safely in low-resource emergency settings when a structured, multidisciplinary approach is used. The controlled use of a handheld metal cutter-combined with soft-tissue protection, continuous monitoring, and appropriate sedation allowed successful removal of a rigid metal vessel without injury. Although specialized ring-cutting or orthopedic tools are ideal, this case highlights that simple, readily available equipment can be effective when used with careful planning. Increased awareness of such improvised yet safe techniques may help clinicians manage similar presentations confidently while prioritizing airway safety and minimizing soft-tissue harm.

Patient Consent

Written informed consent for publication of the case details, photographs, and video was obtained from the child's parents/legal guardians.

References

1. Brown K, Patel A. Management of pediatric foreign body entrapment in emergency settings. *Emerg Med J*. 2019;36:245-9.
2. Singh S, Kaur M. Safe removal techniques for rigid metallic entrapments in children. *J Paediatr Surg Case Rep*. 2021;68:101-4.
3. Royal College of Emergency Medicine. Procedural sedation in children: Clinical guidelines. RCEM; 2020.
4. Johnson D. Protecting soft tissues during metal-cutting procedures in pediatric emergencies. *BMJ Case Rep*. 2018;2018:bcr20182234.



Figure 1: Initial phase of first flap creation and attempted removal.

A) Toddler on arrival with a metal vessel firmly impacted over the perioral region. Mild facial erythema is visible, but the airway remains patent and the child is alert and responsive. Initial attempts at non-invasive removal using lubrication and gentle manual traction. The rigid structure and tight seal of the vessel prevented successful extraction.

B) Preparation for controlled removal: protective gauze and tongue depressors placed between the metal surface and the child's skin to prevent thermal or mechanical injury during cutting.

C) Application of a handheld metal cutter to the vessel under continuous monitoring. Sedation and secure wrapping minimize movement and ensure procedural safety.

D) First cut complete safely but still unable to separate two sides.

E) Second cut parallel completed.

F) Flap tried to move out.

G) First flap fully raised.

H) Trial at removal failed, further cuts were then planned as shown in Figure.

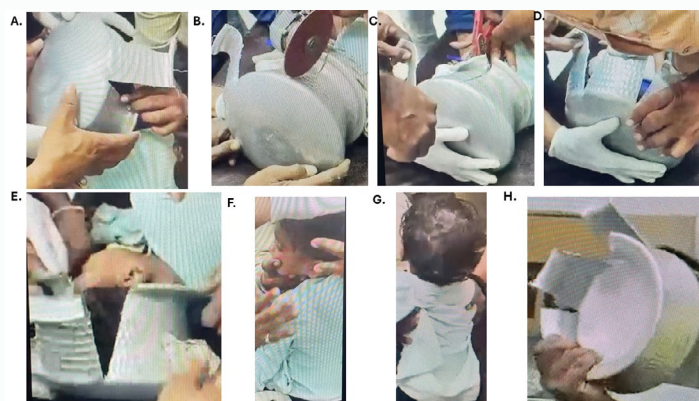

Figure 2: Final phase of two flap raised and the impacted metal vessel safely removed.

A) Removal tried in sitting position but could not get it out.

B) The vessel having completion of two opposing cuts, allowing controlled expansion of the metal without sharp edges contacting the skin.

C) Raising the second flap.

D) Both flaps moved away.

E) Slow removal was possible.

F) Fully removed note successful removal of the vessel with no lacerations or burns. Mild transient erythema is present, with no evidence of soft-tissue compromise.

G) No injuries all around.

H) The final appearance of the metal vessel after removal.

<https://youtu.be/N3UIIZOZkNE>

Video 1: Stepwise demonstration of the safe removal of a tightly impacted metal vessel from the head and face of a toddler. The video shows: Initial assessment; unsuccessful lubrication attempts; placement of protective barriers; controlled use of a handheld metal cutter; gradual expansion of the vessel; and final atraumatic removal. Continuous monitoring, analgesia, and multidisciplinary teamwork ensured airway safety and prevented soft-tissue injury throughout the procedure